

BROWNIE JAMES

Owner: Heather J. James
Species: Canine
Breed: German Shepherd
Gender: Female
Age: 1 Year
Patient ID: 176539

Happy Paws Animal Hospital
 759 Timberbrook Lane
 Denver, Colorado, 80202
Report ID: 7478
Date of Receipt: 2020-06-10

Tests

	Confidence
Hip Osteoarthritis	
Spondylosis	
Thoracolumbar Disc Space Narrowing	
Shoulder Arthropathy	
Vertebral Heart Score	
Renal Mineralization	
Stifle Effusion	
Two Populations of Small Intestine	
Aggressive Bone Lesion	
Appendicular Bone Fracture	
Bronchial Pulmonary Pattern	
Caudodorsal Parenchymal Pattern	
Cervical Disc Space Narrowing	
Colonic Foreign Material	
Cranioventral Parenchymal Pattern	
Diffuse Parenchymal Pattern	
Esophageal Distention	
Esophageal Foreign Body	
Gastric Dilatation and Volvulus	
Gastric Distention	
Gastric Material	
Hepatomegaly	
Mid Abdominal Mass	
Pelvic Fracture	
Peritoneal Fluid	
Pleural Fluid	
Pleural Gas	
Pulmonary Mass(es)	
Pulmonary Nodule	
Retroperitoneal Fluid	

Small Intestinal Foreign Material



Small Intestinal Plication



Small Kidney



Splenomegaly



Urethral Calculi



Urinary Bladder Calculi



Peter Walker, DVM

Radiology Images



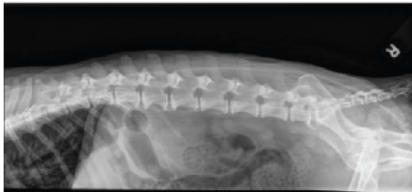

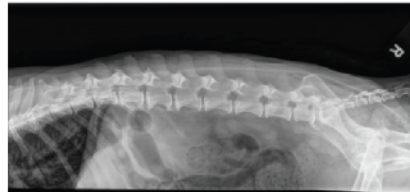

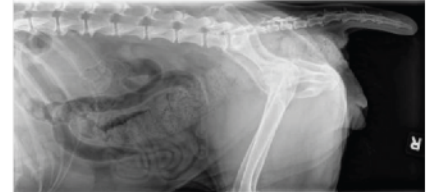

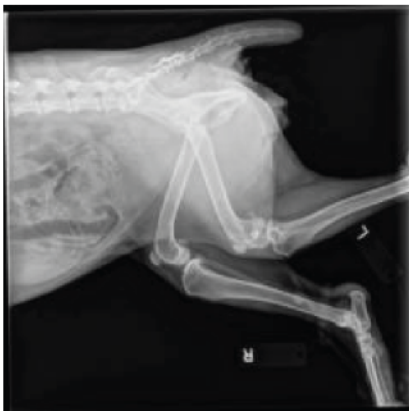

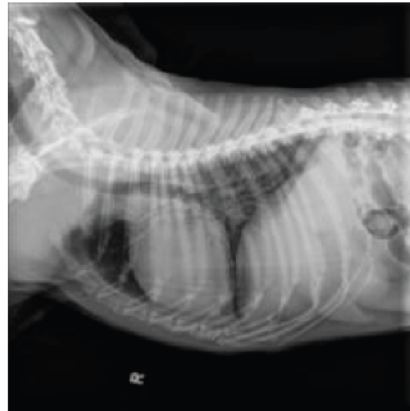

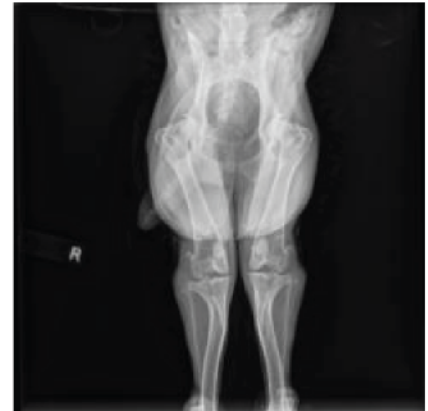

These results were generated by computer assisted technology.
Should a specific anatomy or condition not be listed that does not imply normal or abnormal, rather it could not be determined.
Only a veterinarian can make a final diagnosis.